Piggy Muscles

“Flashcards”

Example of a Well-Dissected Rear-End



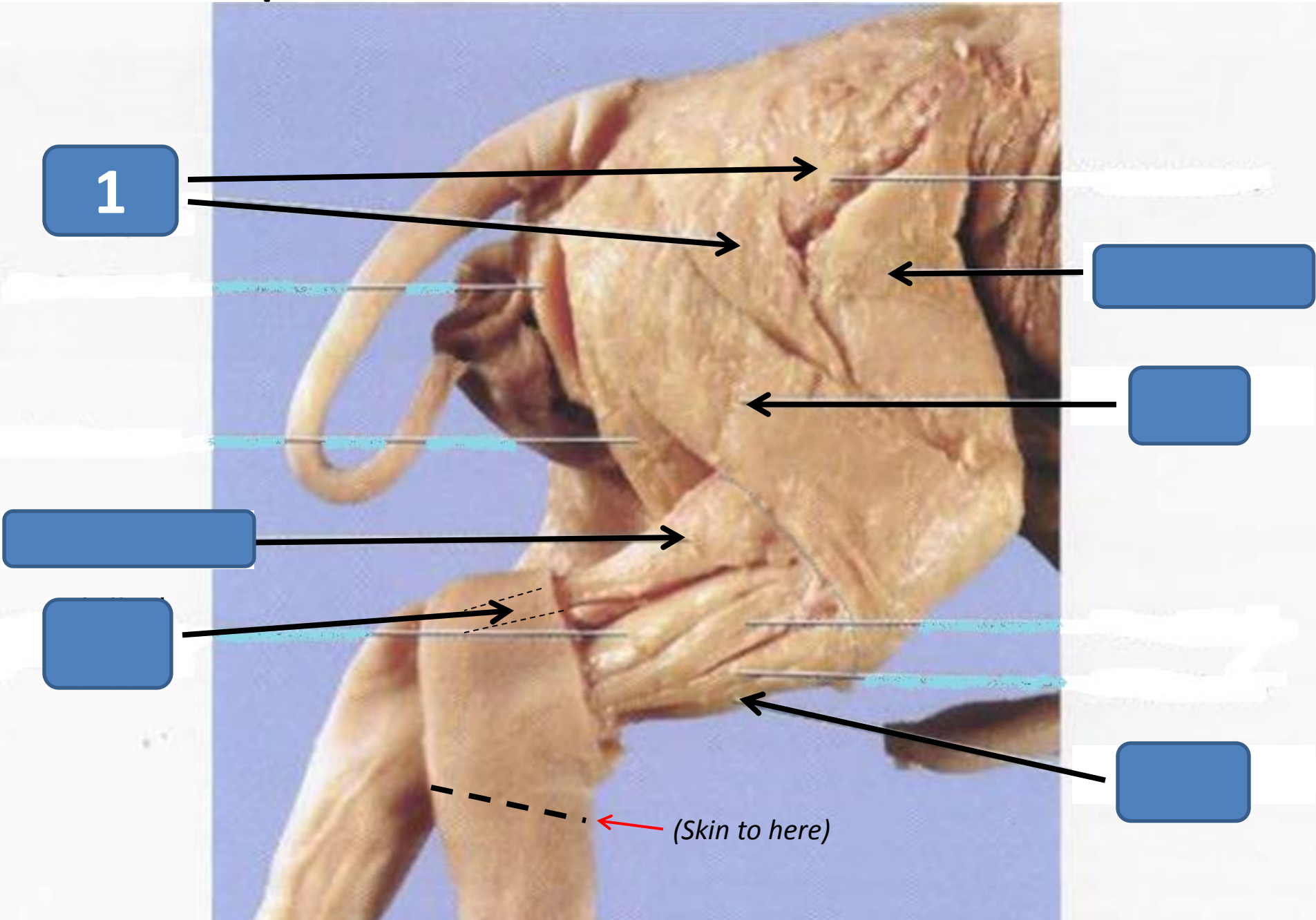

Gluteal Muscles

Example of a Well-Dissected Rear-End



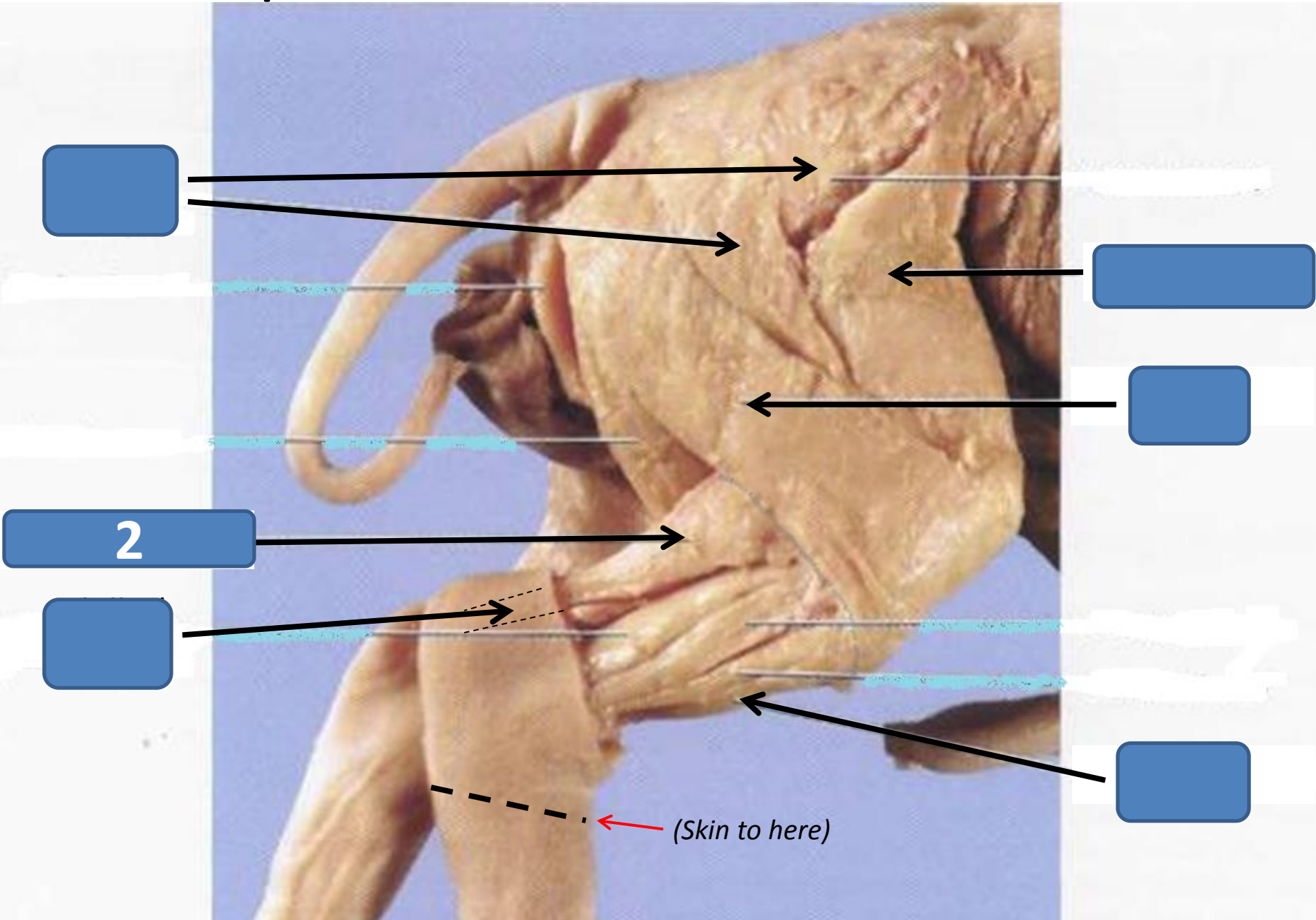

Gastrocnemius

Example of a Well-Dissected Rear-End



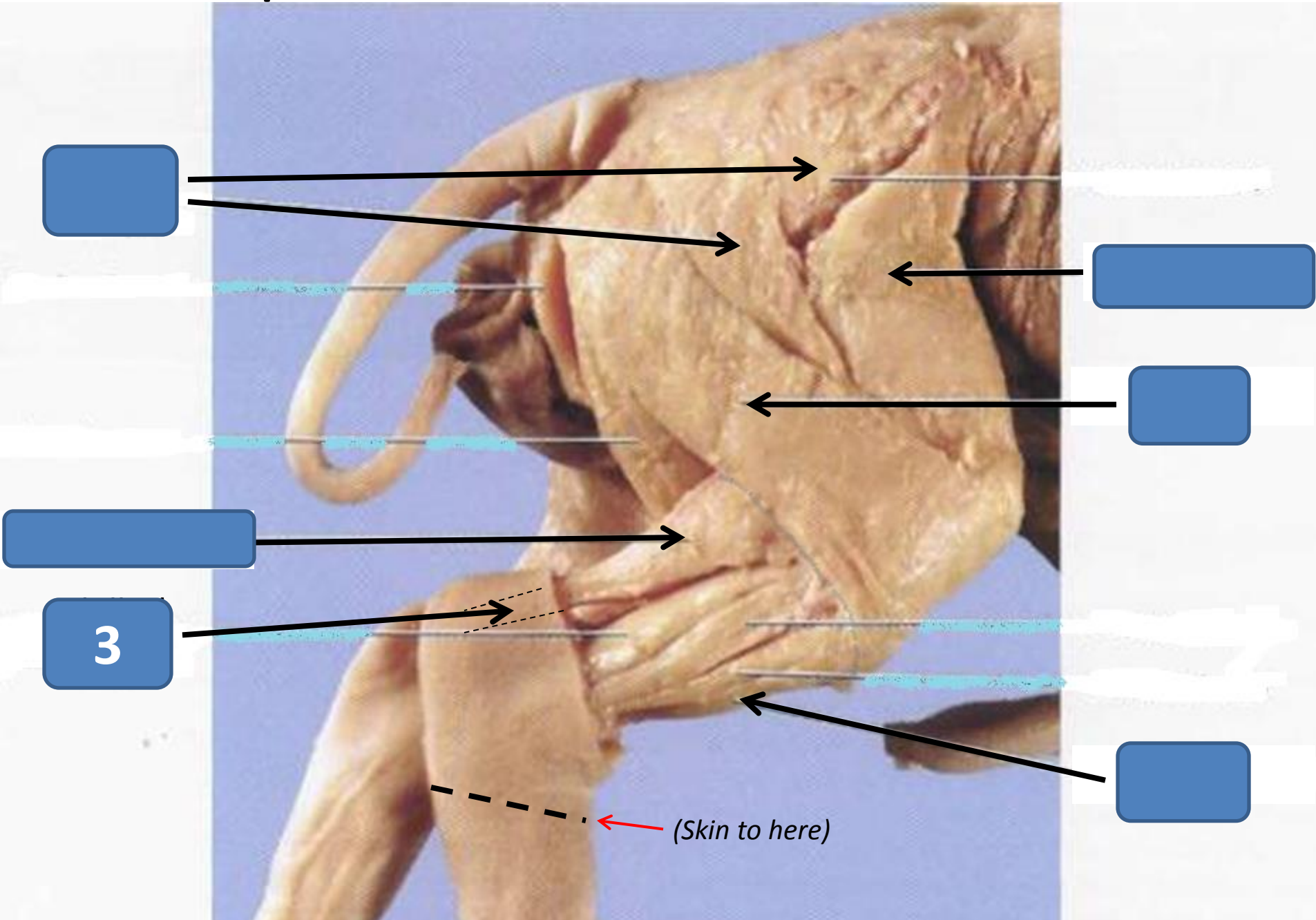

Achilles Tendon

Example of a Well-Dissected Rear-End



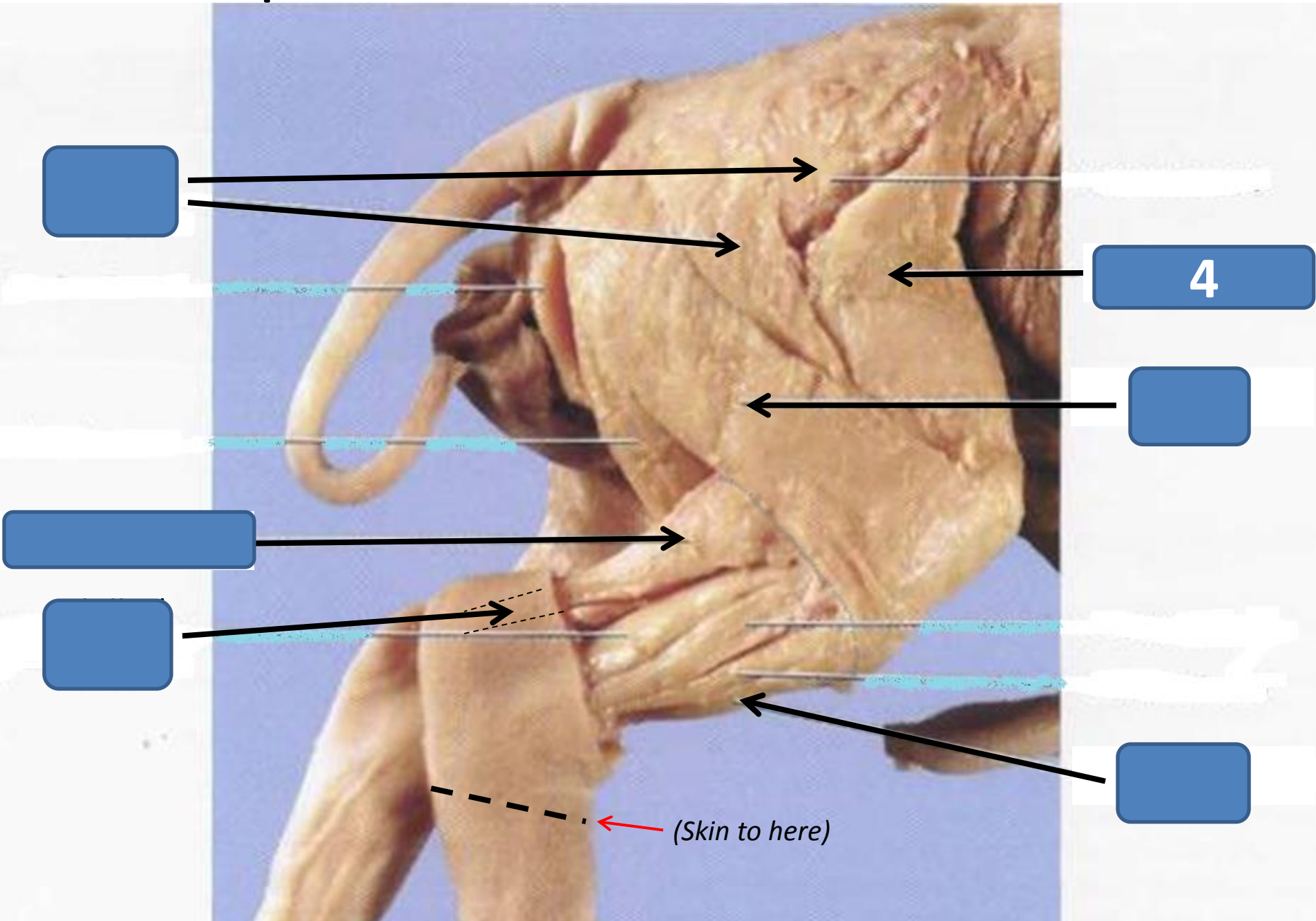

Tensor Fasciae

Example of a Well-Dissected Rear-End



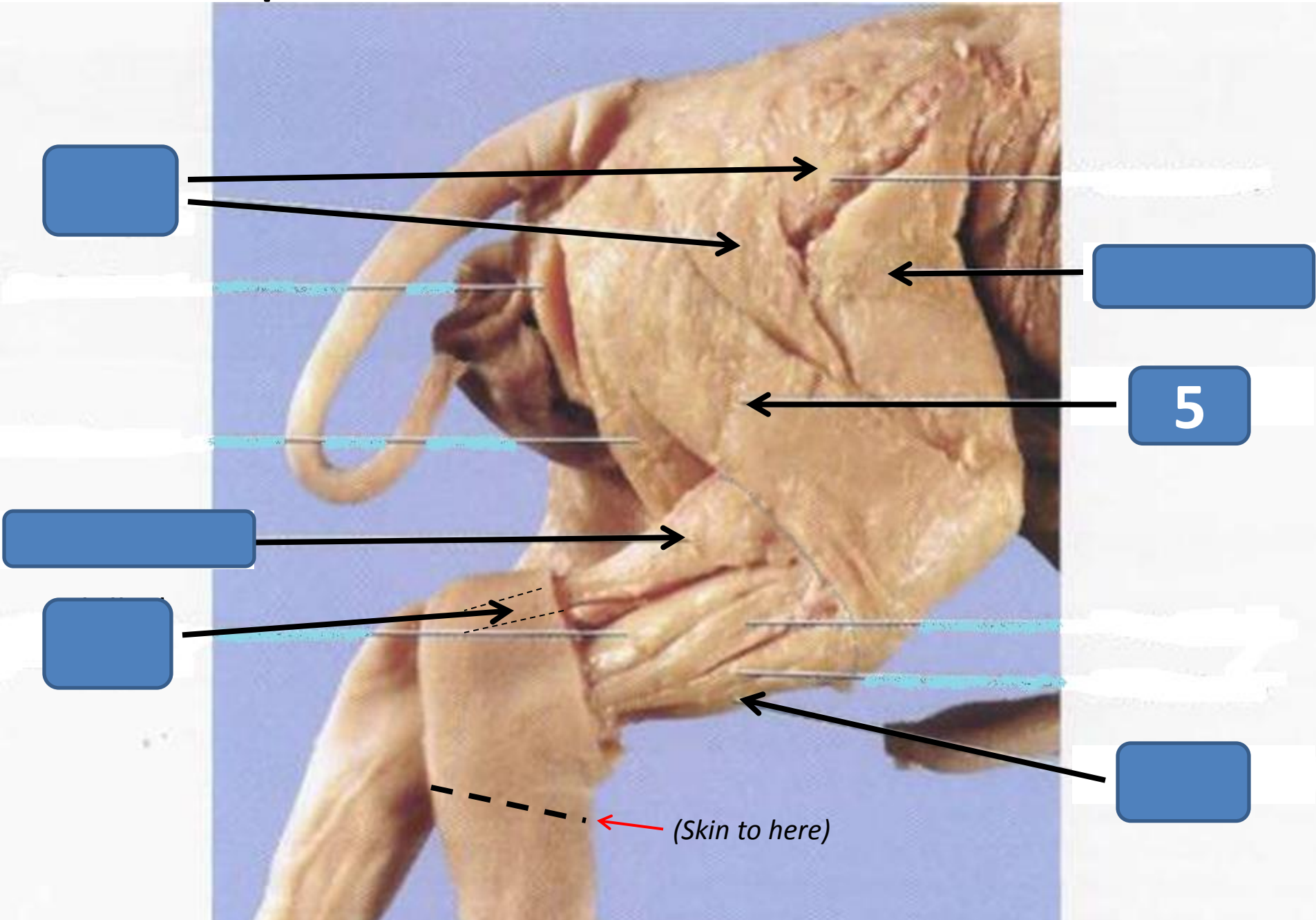

Biceps Femoris

Example of a Well-Dissected Rear-End



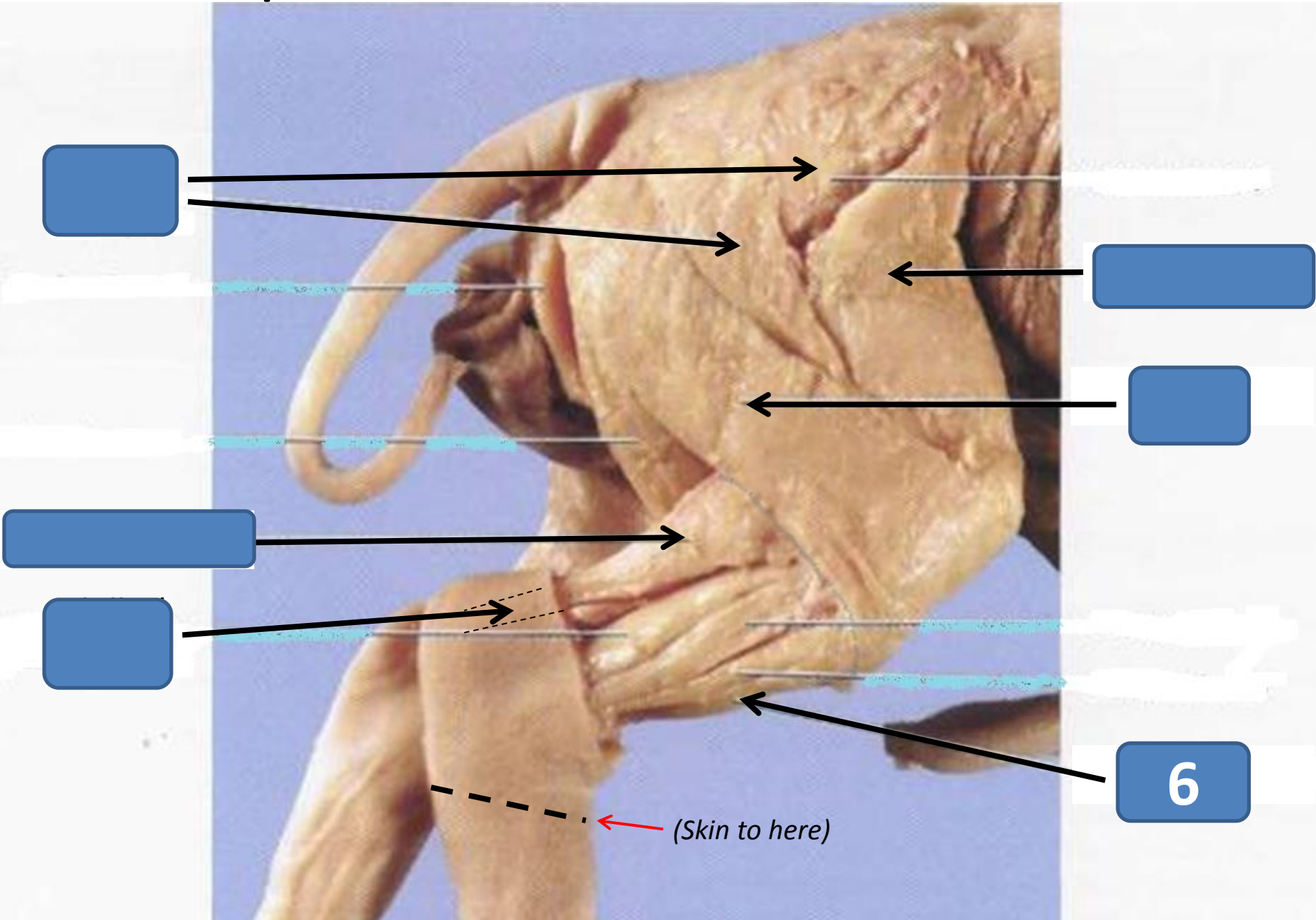

Tibialis Anterior

Head & Neck Muscles



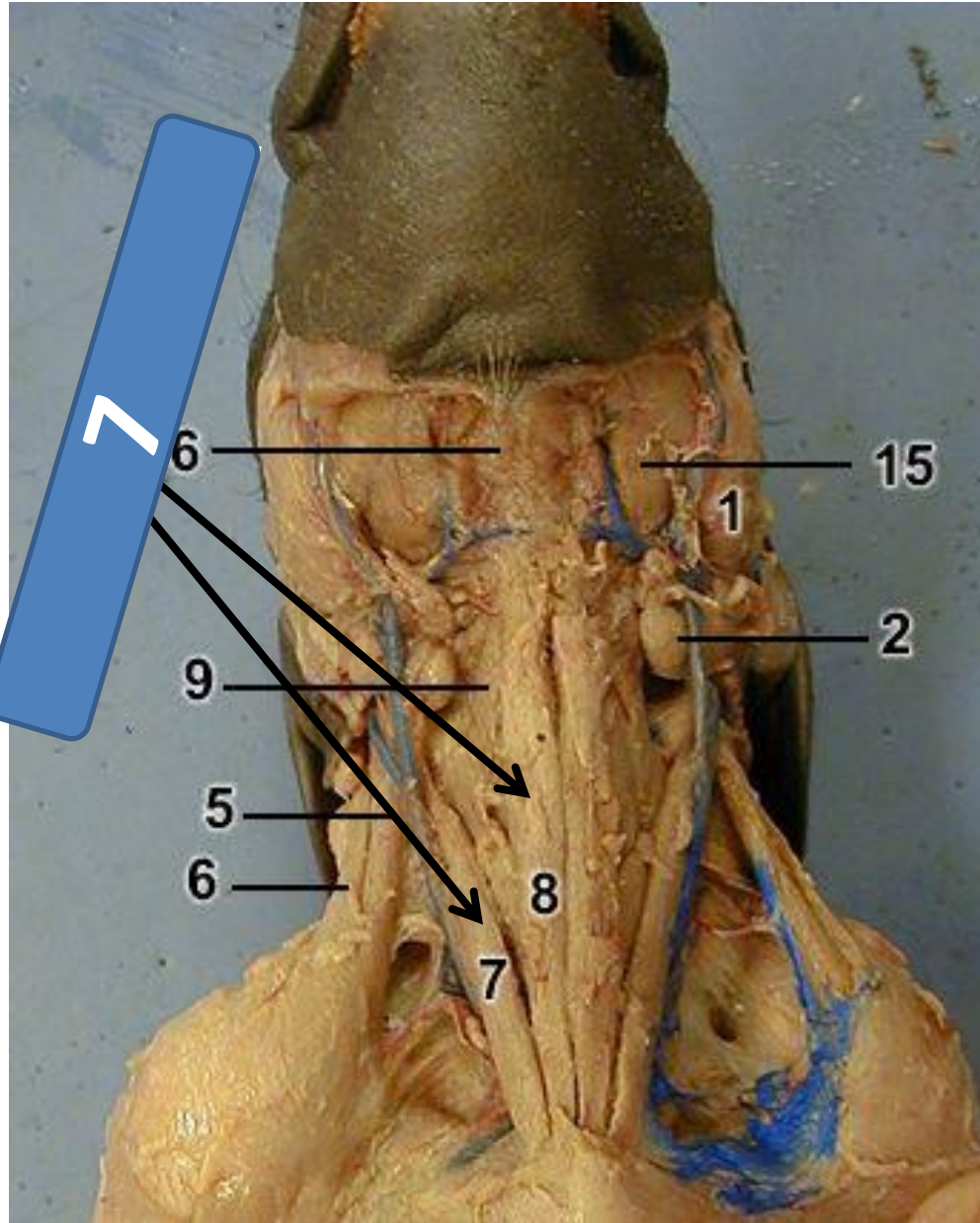

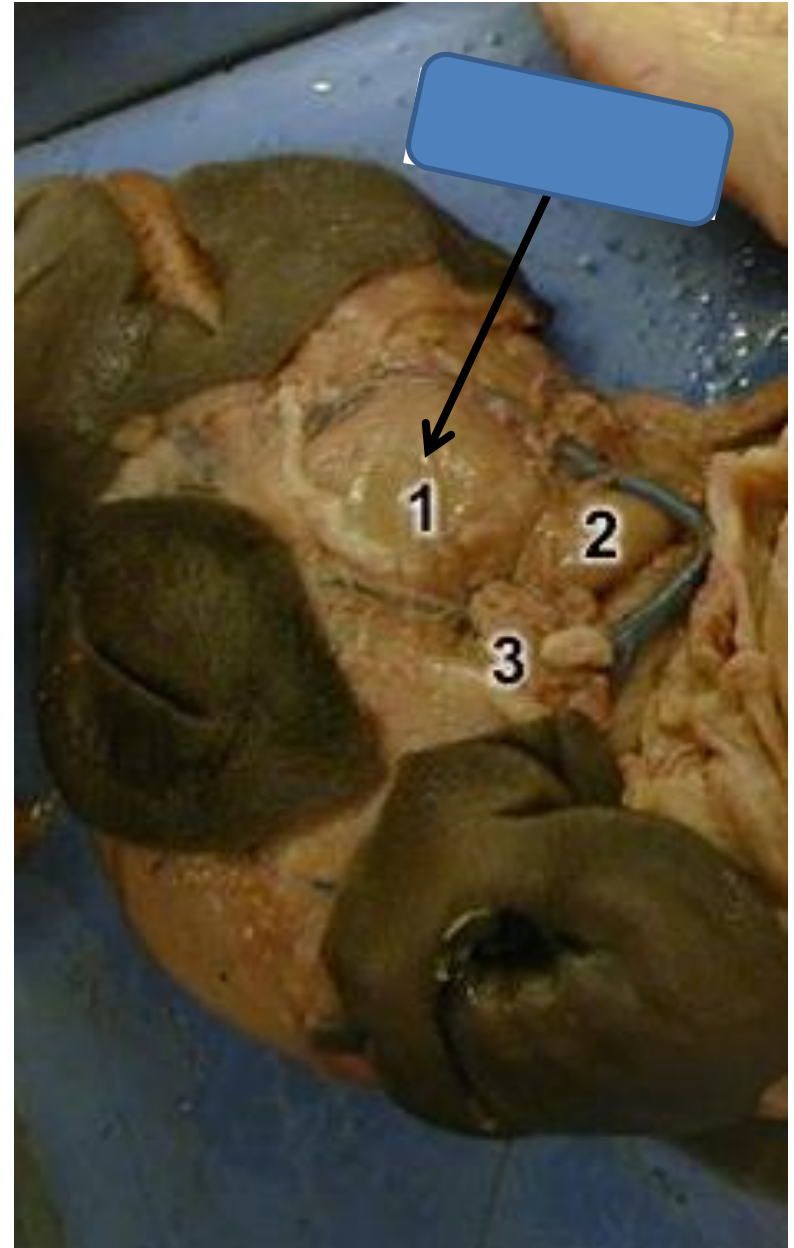

Sternocleidomastoid

Shoulder Muscles



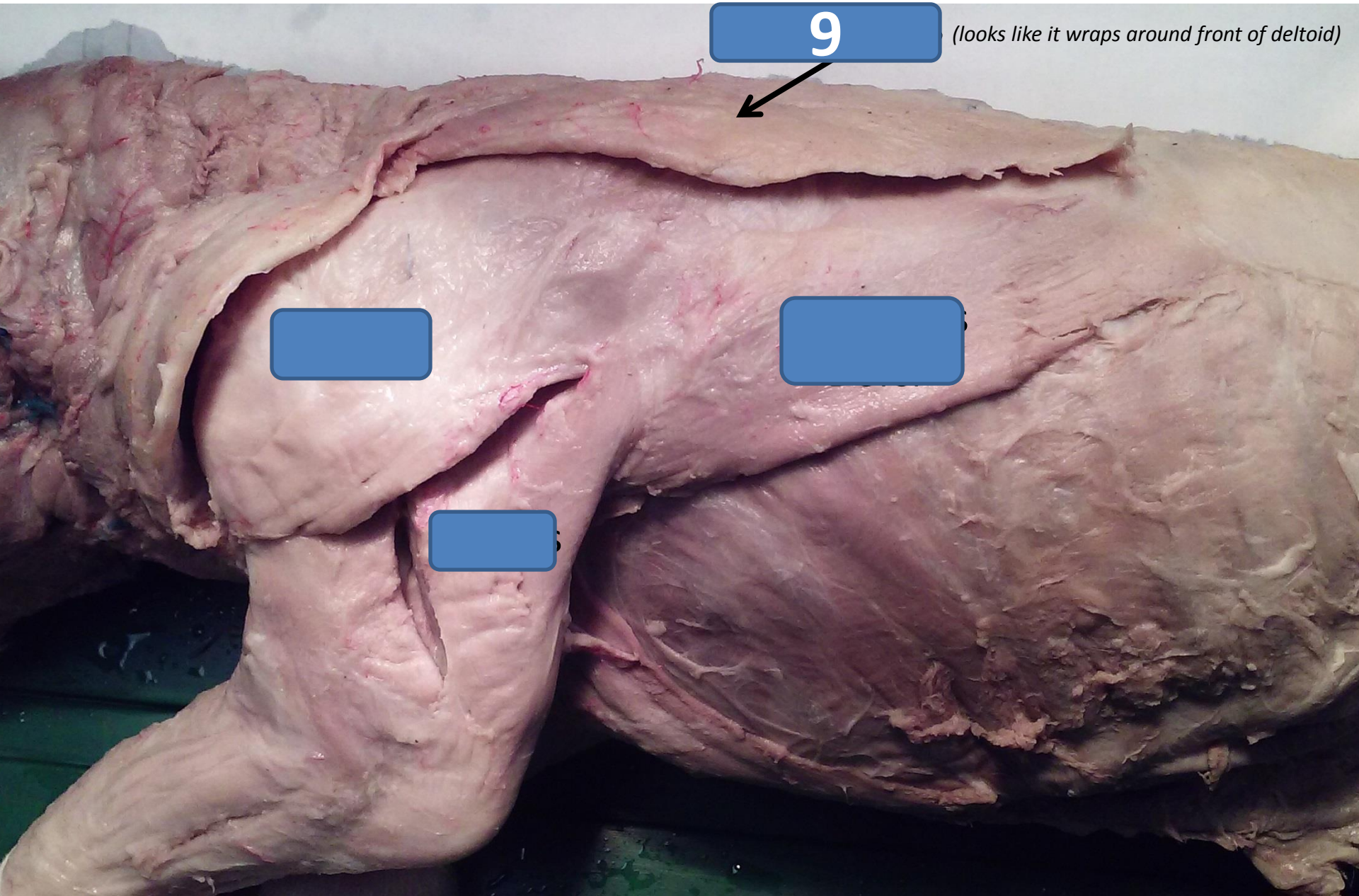

Trapezium

Shoulder Muscles



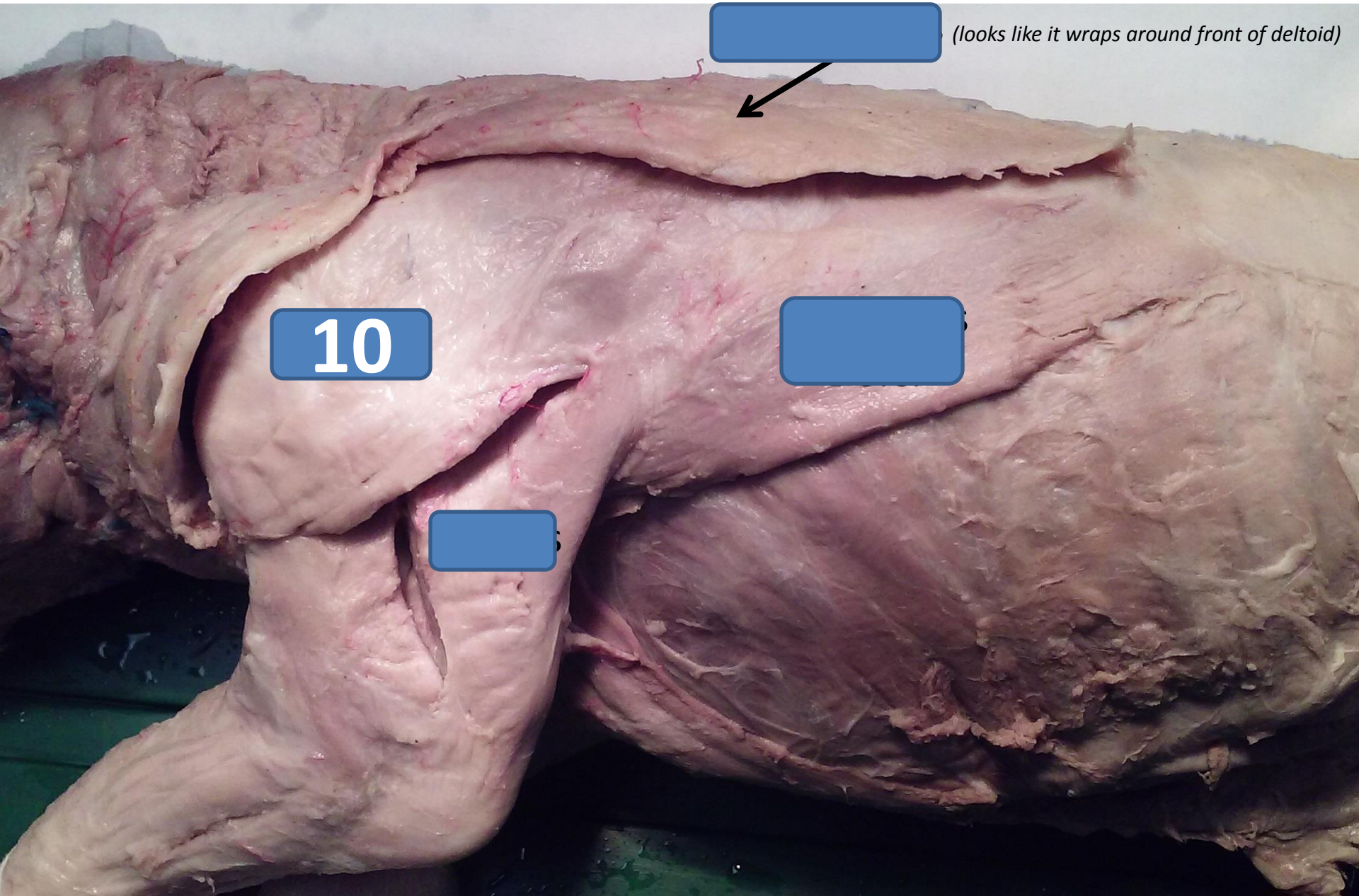

Deltoid

Shoulder Muscles



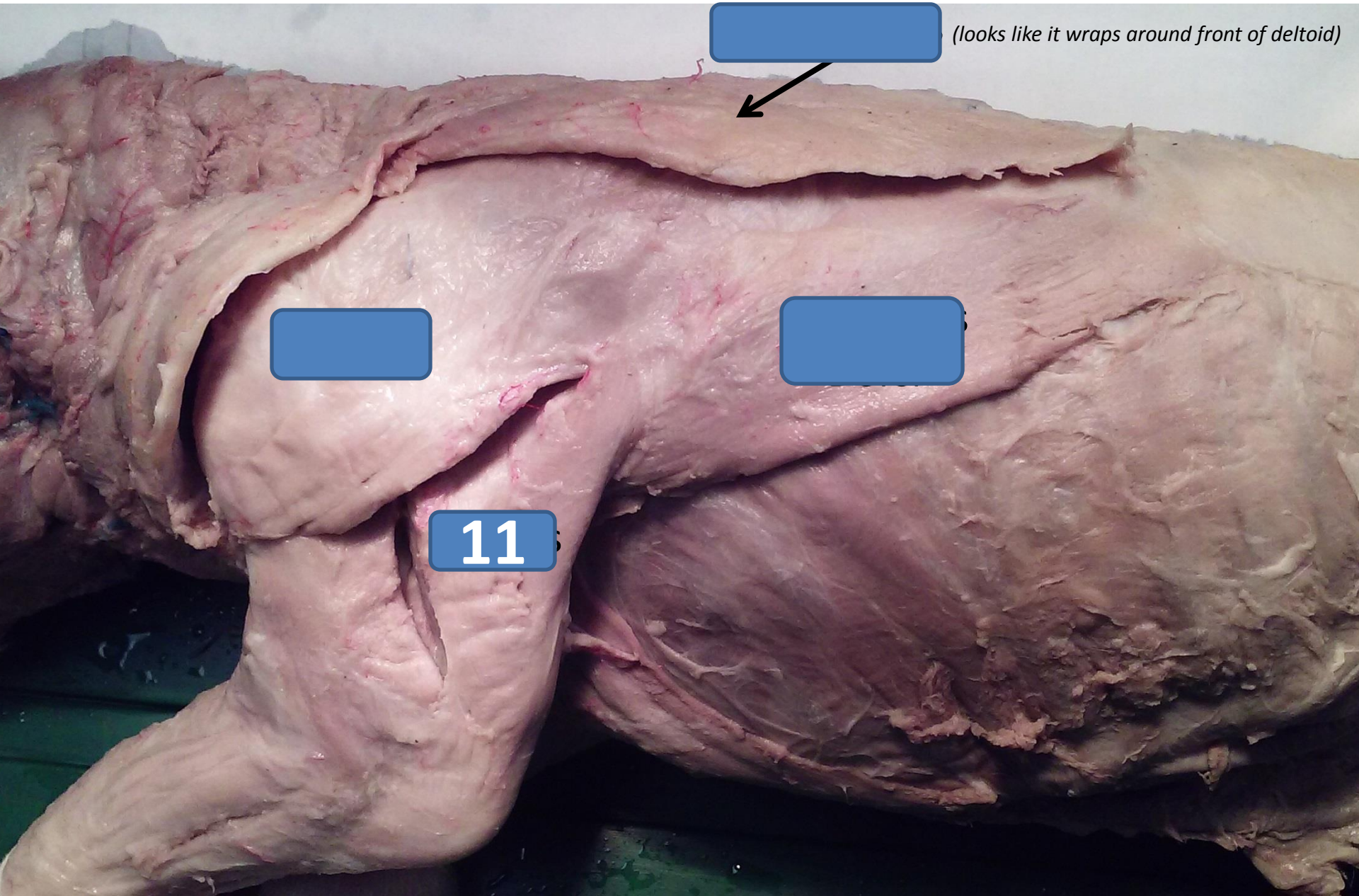

Triceps

Shoulder Muscles



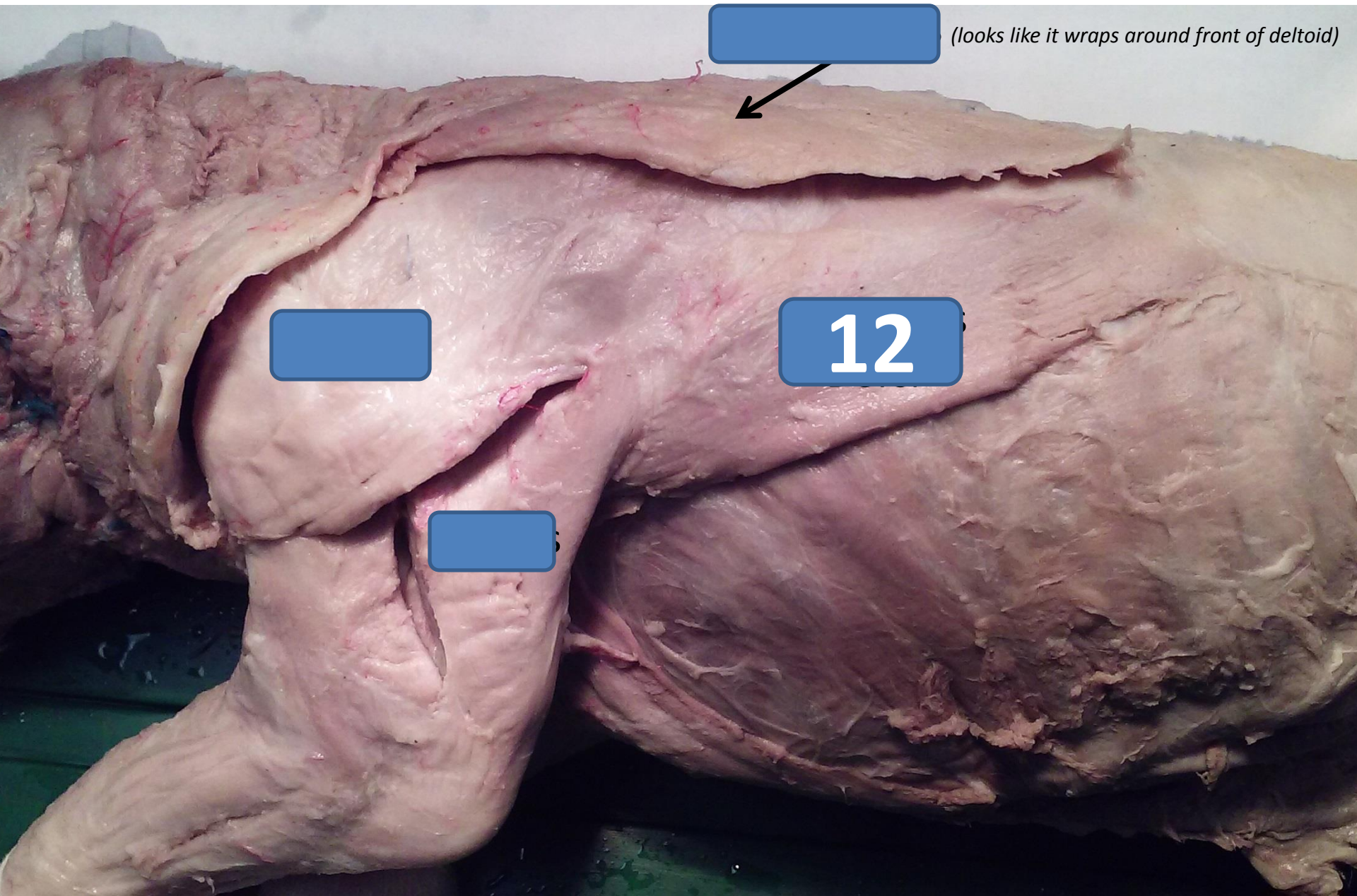

Latissimus Dorsi

Chest



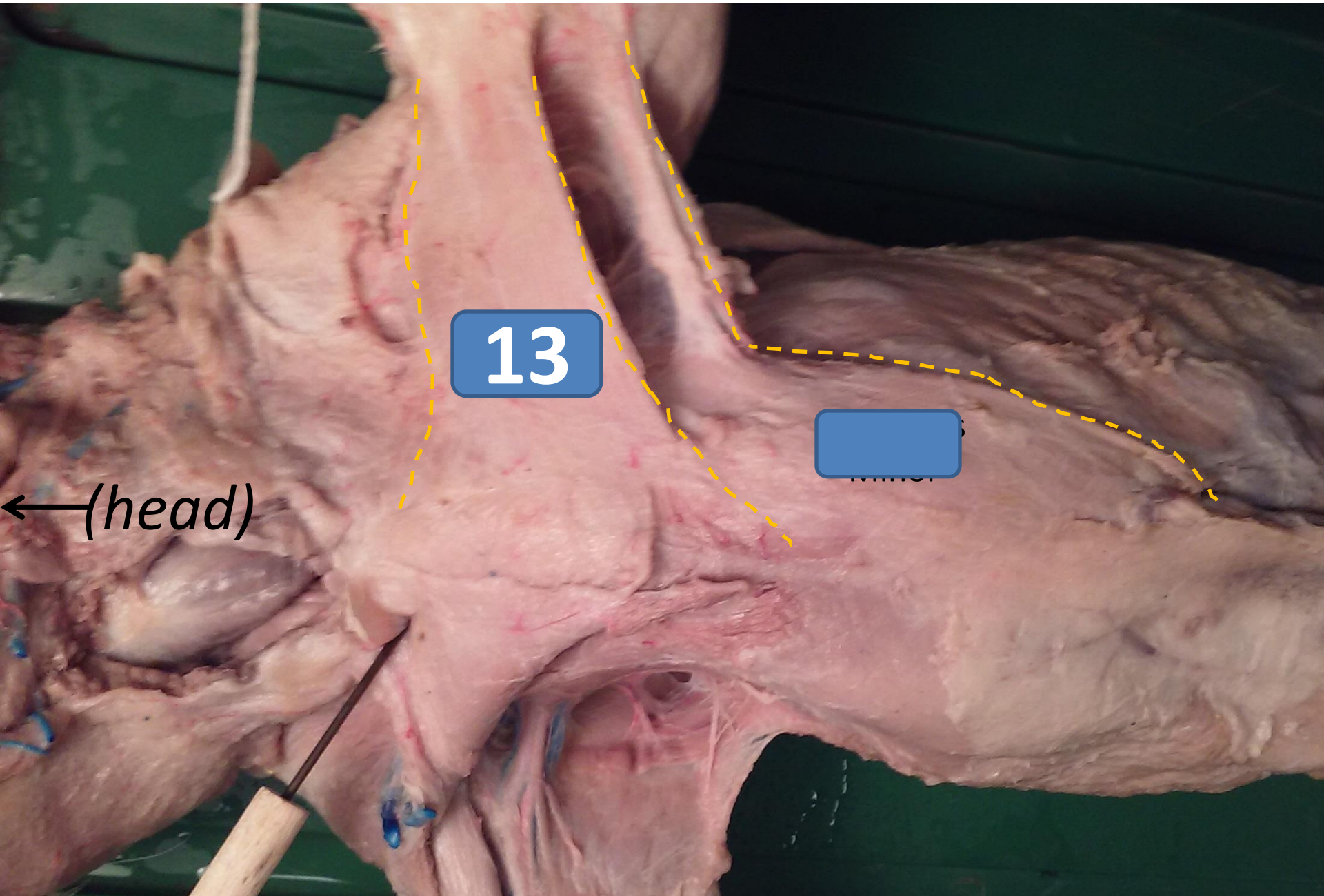

13

intercostal

← (head)

Pectoralis Major

Chest



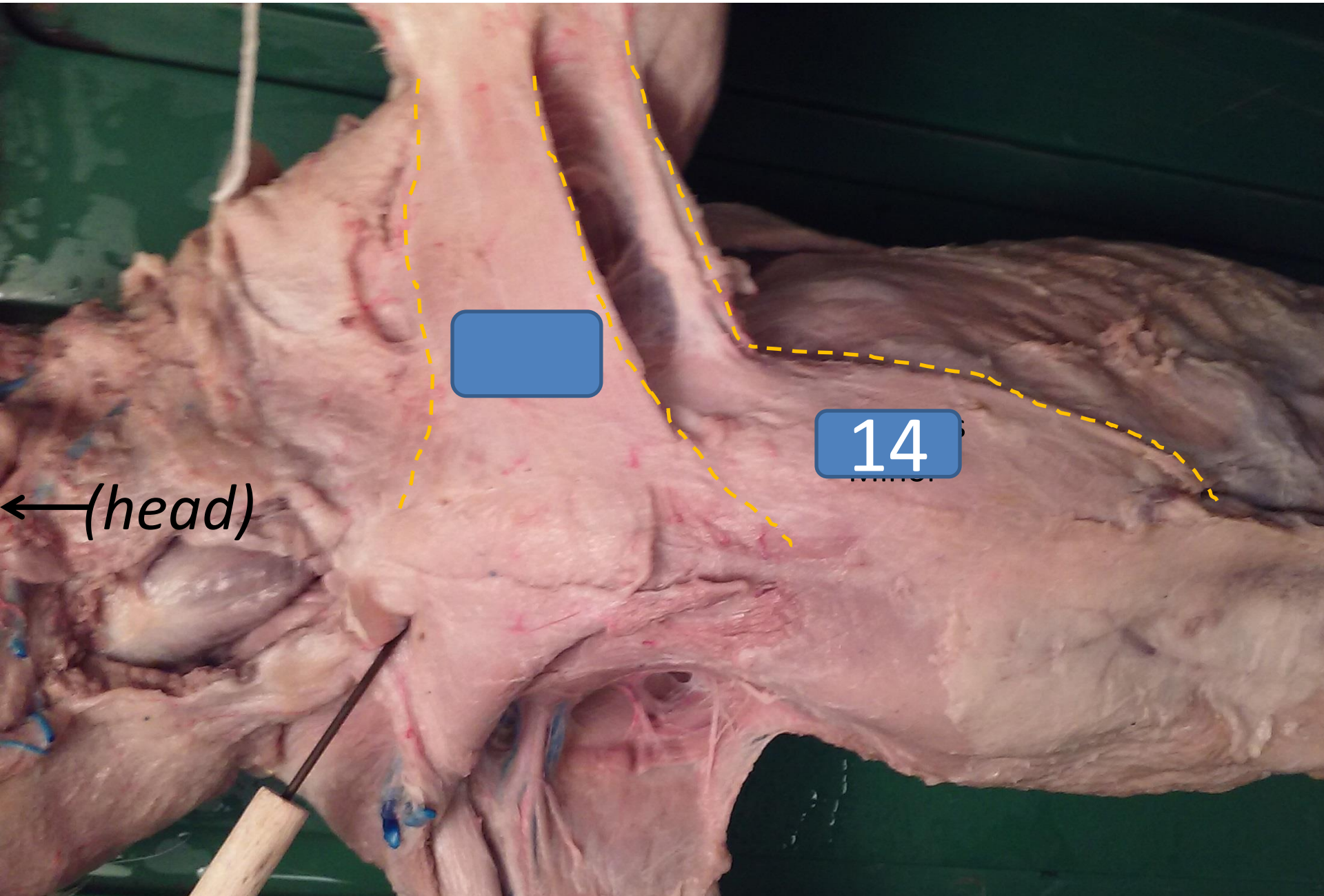

[Blue box]

14

← (head)

Pectoralis Minor

Forelimb



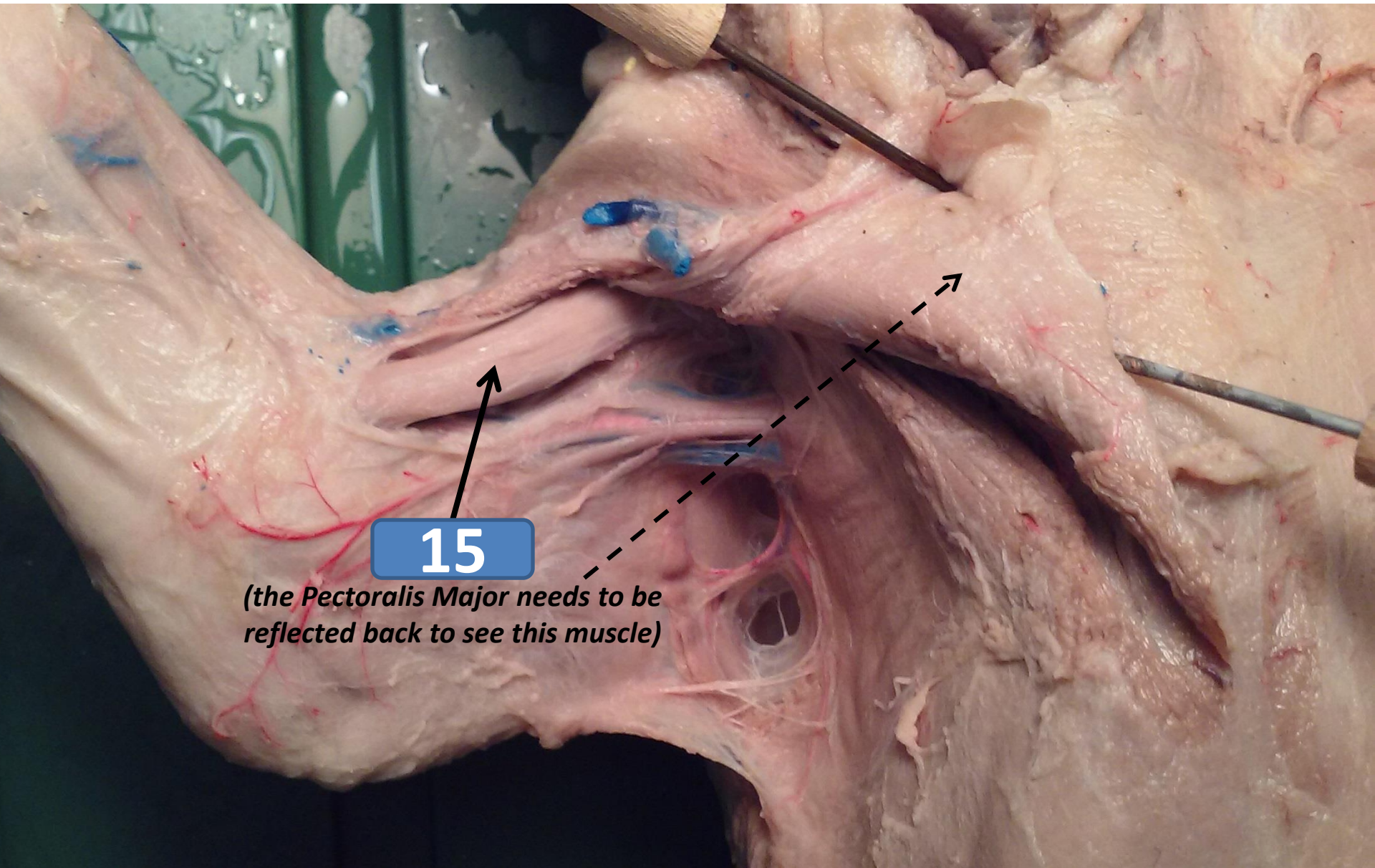

15

(the Pectoralis Major needs to be reflected back to see this muscle)

Biceps Brachii

16

(around abdomen)



(between the ribs)



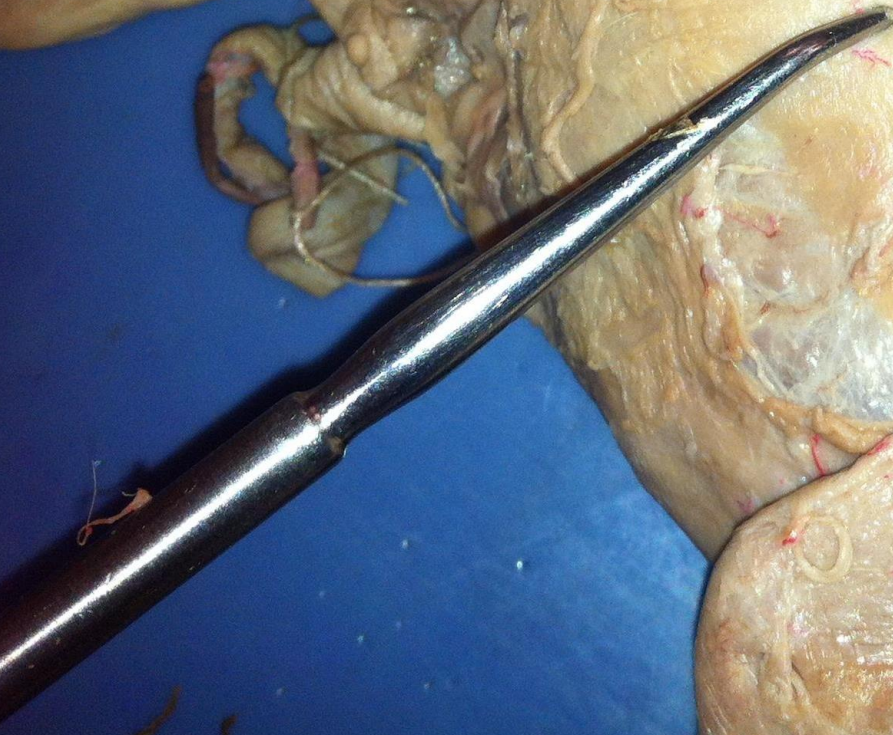

External Oblique

(around abdomen)



17

(between the ribs)



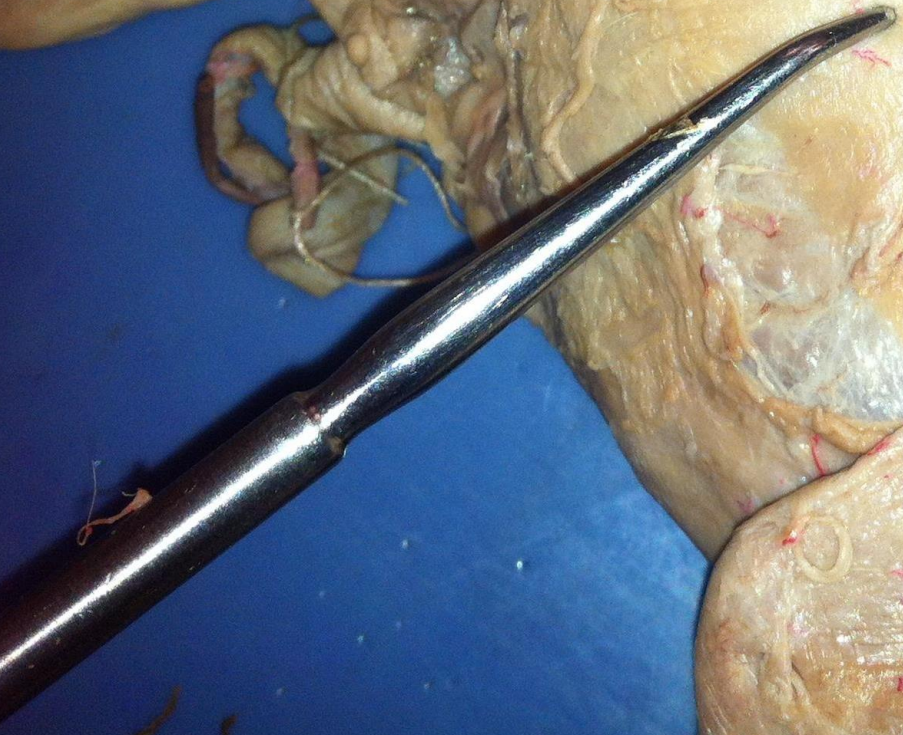

External
Intercostals